The 2001 Bethesda System Terminology

BARBARA S. APGAR, M.D., M.S., and LAUREN ZOSCHNICK, M.D. University of Michigan Medical School, Ann Arbor, Michigan THOMAS C. WRIGHT, JR., M.D., Columbia University College of Physicians and Surgeons, New York, New York

The 2001 Bethesda System for reporting cervical or vaginal cytologic diagnoses is an incremental change in the uniform terminology introduced in 1988 and revised in 1991. The 2001 Bethesda System includes specific statements about specimen adequacy, general categorization, and interpretation and results. In the adequacy category, "satisfactory" and "unsatisfactory" are retained, but "satisfactory but limited by" is eliminated. The new category of "atypical squamous cells" (ASC) replaces the category of "atypical squamous cells of undetermined significance" (ASCUS) and is divided into qualifiers of (1) ASC of "undetermined significance" (ASC-US) and (2) "cannot exclude high-grade squamous intraepithelial lesion (HSIL)," or (ASC-H). The categories of ASCUS, "favor reactive" and "favor neoplasia" are eliminated. The terminology for low-grade squamous intraepithelial lesions (LSILs) and HSILs remains unchanged. The category of "atypical glandular cells of undetermined significance" (AGUS) is eliminated to avoid confusion with ASCUS and is replaced by the term "atypical glandular cells" (AGC), with attempts to identify whether the origin of the cells is endometrial, endocervical, or unqualified. "Endocervical adenocarcinoma in situ" and "AGC, favor neoplastic" are included as separate AGC categories. The presence of normal or abnormal endometrial cells is to be reported in women who are at least 40 years of age. Educational notes and comments on ancillary testing may be added as appropriate. (Am Fam Physician 2003;68:1992-8. Copyright© 2003 American Academy of Family Physicians)

This article exemplifies the AAFP 2003 Annual Clinical Focus on prevention and health promotion.

See page 1898 for definitions of strength-of-evidence levels.

he Bethesda System (TBS) for reporting cervical or vaginal cytologic diagnoses was introduced in 19881 and revised in 19912 to establish uniform terminology and standardize diagnostic reports. In addition, it introduced a standardized approach for reporting if an individual specimen is adequate for evaluation. TBS 2001 was developed through a process that involved committee review of the literature, solicitation of expert opinions, and discussion of the proposed changes on an interactive Web site.3 [Evidence level C, consensus/expert guidelines] The terminology of TBS 2001,3 which was adopted in May 2001, includes revisions in statements of adequacy, general categorization, and interpretation and results of epithelial cell abnormalities (Table 1).3 The Ameri-

Although an unsatisfactory specimen can represent a benign condition, a considerable number of women with unsatisfactory specimens have a subsequent histologic diagnosis of squamous intraepithelial lesion or cancer. can Society for Colposcopy and Cervical Pathology Consensus Conference subsequently developed guidelines for the management of cervical cytologic abnormalities.⁴ [Evidence level C, consensus/expert guidelines]

Specimen Adequacy

TBS 1991² reported the adequacy of cervical cytology preparations in three categories: "satisfactory," "unsatisfactory," and "satisfactory but limited by," or SBLB. SBLB included factors such as the lack of transformation zone components and the presence of partially obscuring factors (i.e., blood or inflammation). This category was confusing to some clinicians and prompted unnecessary repeat testing.

It has been shown that the presence of endocervical cells as a quality indicator of adequate sampling increases the detection of cervical abnormalities⁵; however, other studies^{6,7} have not demonstrated that a lack of transformation zone components in otherwise negative specimens indicates a higher risk of subsequent detection of histologic high-grade squamous intraepithelial lesions (HSIL). Lack of endocervical cells has not been shown to be associated with an excess of disease in longitudinal studies in which histologic disease,

Downloaded from the *American Family Physician* Web site at www.aafp.org/afp. Copyright© 2003 American Academy of Family Physicians. For the private, noncommercial use of one individual user of the Web site. All other rights reserved.

TABLE 1

The 2001 Bethesda System for Reporting Cervical Cytologic Diagnoses

Specimen adequacy

Satisfactory for evaluation

Presence or absence of endocervical or transformation zone components or other quality indicators such as partially obscuring blood or inflammation

Unsatisfactory for evaluation (specify reason)

Specimen rejected or not processed (specify reason)

Specimen processed and examined, but unsatisfactory for evaluation of epithelial abnormalities (specify reason)

General categorization (optional)

Negative for intraepithelial lesion or malignancy

Epithelial cell abnormality

Othe

Interpretation/result

Negative for intraepithelial lesion or malignancy

Organisms

Trichomonas vaginalis

Fungal organisms morphologically consistent with Candida species

Shift in flora suggestive of bacterial vaginosis

Bacteria morphologically consistent with Actinomyces species

Cellular changes consistent with herpes simplex virus

Other non-neoplastic findings (optional to report)

Reactive cellular changes associated with:

Inflammation (includes typical repair)

Radiation

Intrauterine contraceptive device

Glandular cells status posthysterectomy

Atrophy

Epithelial cell abnormalities

Squamous cell

Atypical squamous cells (ASC)

ASC of undetermined significance (ASC-US)

ASC, cannot exclude high-grade squamous intraepithelial lesion (ASC-H)

Low-grade squamous intraepithelial lesion (LSIL)

Encompassing: human papillomavirus, mild dysplasia, and cervical intraepithelial neoplasia (CIN) 1

High-grade squamous intraepithelial lesion (HSIL)

Encompassing: moderate and severe dysplasia, carcinoma in situ, CIN 2, and CIN 3 $\,$

Squamous cell carcinoma

Glandular cell

Atypical glandular cells (AGC)

Specify endocervical, endometrial, or glandular cells not otherwise specified Atypical glandular cells, favor neoplastic

Specify endocervical or not otherwise specified

Endocervical adenocarcinoma in situ (AIS)

Adenocarcinoma

Other (list not comprehensive)

Endometrial cells in a women 40 years or older

Automated review and ancillary testing (include if appropriate) Educational notes and suggestions (optional)

Adapted with permission from Solomon D, Davey D, Kurman R, Moriarty A, O'Connor D, Prey M, et al. The 2001 Bethesda System: terminology for reporting results of cervical cytology. JAMA 2002;287:2116.

rather than cytologic prediction of disease, is the end point.⁸

Partially obscuring factors also have not been shown to increase the risk for a falsenegative report. In TBS 2001, the SBLB category is eliminated, and comments about transformation zone components or partially obscuring factors are placed in the satisfactory or unsatisfactory categories as a means of providing feedback to improve specimen adequacy (*Table 2*). Because specimens lacking a transformation zone component now will be reported as "satisfactory for evaluation," clinicians should read the narrative report carefully to learn that the transformation zone was not sampled.

Merely eliminating SBLB will not change the cytologic appearance of the specimens. This, in conjunction with the introduction of specific numeric criteria for the number of cells that must be present on a slide for it to be classified as satisfactory for evaluation, means that the rate of unsatisfactory specimens likely will increase significantly.¹¹

The unsatisfactory category includes specimens that do not contain sufficient cells for reliable interpretation. However, any specimen with abnormal cells will be described as satisfactory for evaluation regardless of the number of cells present.³ This does not mean that an unsatisfactory specimen reflects the absence of a neoplastic process. Although an unsatisfactory specimen can represent a benign condition, a considerable number of women with unsatisfactory specimens have a subsequent histologic diagnosis of squamous intraepithelial lesion (SIL) or cancer.¹²

General Categorization

In TBS 2001, cervical cytologic specimens that contain no epithelial abnormalities are listed under the category "negative for intraepithelial lesion or malignancy." This category now encompasses the previous categories of "within normal limits" and "benign

TABLE 2

Terminology Revisions in the 2001 Bethesda System

Eliminated

Satisfactory but limited by
Benign cellular changes (as a separate category)
Atypical squamous cells of undetermined
significance (ASCUS), favor reactive
ASCUS, favor neoplastic
Atypical glandular cells of undetermined
significance (AGUS), favor reactive
AGUS, favor dysplasia
Hormonal evaluation

Added

"Other" category to include endometrial cells in women at least 40 years of age
Atypical glandular cells (AGC)
AGC, favor neoplastic
Endocervical adenocarcinoma in situ
Atypical squamous cells of undetermined significance (ASC-US)
Atypical squamous cells, cannot exclude high-grade squamous intraepithelial lesion (ASC-H)
Automated review
Ancillary testing

Other modifications

Renaming "within normal limits" to "negative for intraepithelial lesion or malignancy"

Organisms and other non-neoplastic findings optional under "negative for intraepithelial lesion or malignancy"

Information from references 1 and 3.

cellular changes"¹³ (*Table 2*).^{1,3} The presence of organisms (listed as "infections" in TBS 1991²) such as *Trichomonas vaginalis* or fungal organisms consistent with Candida species will be included as a comment in this "negative" category. Components that are optionally listed in the negative category include atrophy, radiation, and inflammation.

Interpretation/Result EPITHELIAL CELL ABNORMALITY, SQUAMOUS

Atypical Squamous Cells. Since TBS 1988,¹ the category of "atypical squamous cells of undetermined significance" (ASCUS) has included cells for which a reliable interpretation of SIL cannot be made although the cells contain features that are more marked than merely reactive changes.¹⁴ Subcategories of ASCUS were not used in TBS 1991,² but in an attempt to define risk, it was suggested that

qualifiers such as "ASCUS, favor reactive," or "ASCUS, favor neoplastic" could be used. However, no consensus was reached on how to define each subcategory, and numerous studies showed that the use of these qualifiers was nonreproducible.¹⁵

In addition, several studies demonstrated that the diagnosis of ASCUS cannot be ignored. A study¹⁶ of 4,143 diagnoses of ASCUS with subsequent histology reported that in 63 percent of the women, SIL or malignancy was detected on further follow-up. In a study¹⁷ correlating cervical cytology and subsequent histology in 560 women with ASCUS, 17 percent of the follow-up biopsies demonstrated HSIL, and 19 percent showed a low-grade squamous intraepithelial lesion (LSIL).

Another study of more than 46,000 women receiving routine cervical cytologic screening demonstrated that the most common cytologic result immediately preceding the diagnosis of histologic HSIL or greater was ASCUS (39 percent of all cases of HSIL or cancer).¹⁸

Although ASCUS was a problematic category because of poor interobserver reproducibility, 19,20 there was strong support to maintain an equivocal category in TBS 2001, 3 based on studies indicating that ASCUS is an important contributor to high-grade cervical disease. Complete elimination of the ASCUS category would result in some histologic high-grade lesions being classified as normal cervical cytology.

In TBS 2001,³ the new category of "atypical squamous cells" (ASC) emphasizes the importance of determining risk status by dividing smears into likelihood of being "negative" or harboring an SIL.¹⁴ ASC was divided into two subcategories: atypical squamous cells "of undetermined significance" (ASC-US) and atypical squamous cells, "cannot exclude HSIL," or ASC-H. TBS 2001³ eliminates ASCUS, "favor reactive" with the intent that most of the specimens in this category will be downgraded to "negative."

In the TBS 2001³ classification system, ASC-US is the more numerically prominent quali-

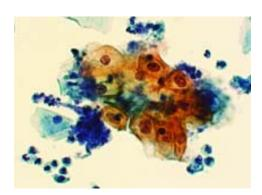

FIGURE 1. Cervical cytology specimen interpreted as atypical squamous cells of undetermined significance (ASC-US). In this specimen, the cytologic features are suggestive, but not diagnostic, of a low-grade squamous intraepithelial lesion (LSIL).

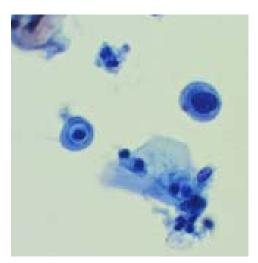

FIGURE 2. Liquid-based cytology specimen showing a single atypical parabasal cell. The cell has many of the cytologic features of high-grade squamous intraepithelial lesions (HSILs)—small cells with increased nuclear/cytoplasmic ratio—but because only a single abnormal cell was identified, the specimen was classified as atypical squamous cells, and cannot exclude HSIL (ASC-H).

fier and should account for 90 to 95 percent of all ASC results (*Figure 1*). The use of the qualifier "undetermined significance" emphasizes that a specific diagnosis cannot be made and that further triage may be appropriate. ASC-

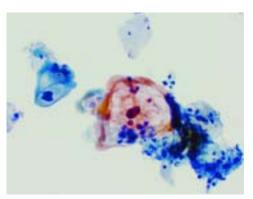

FIGURE 3. Cytopathic effects of human papillomavirus (HPV)—nuclear atypia and perinuclear cytoplasmic cavitation or "halo," the morphologic manifestation of a productive HPV infection of low-grade squamous intraepithelial lesion (LSIL). The nucleus is larger than the nucleus of a normal intermediate squamous cell.

US will include most cytology results previously categorized as "ASCUS, not otherwise specified" (ASCUS-NOS) or "ASCUS, favor SIL." ASC-US excludes cytology suggestive of HSIL. ASC-H is interpreted as cytologic changes that are suggestive of HSIL but lack criteria for definitive interpretation (*Figure 2*).³ ASC-H is the less common qualifier, accounting for 5 to 10 percent of all ASC cases, but the risk of an underlying high-grade lesion is higher in this category than in ASC-US.²¹ The positive predictive value for HSIL (cervical intraepithelial neoplasia [CIN] 2, 3) in ASC-H is higher than in the category ASC-US but not as high as in the category HSIL.²²

Low-Grade Squamous Intraepithelial Lesion. The category of LSIL is unchanged in TBS 2001³ and continues to include the following categories: human papillomavirus (HPV) (Figure 3), mild dysplasia, and CIN 1. The debate at TBS 2001³ concerning CIN 2 being included either in LSIL or HSIL resolved with the decision that the dividing line between LSIL and HSIL would remain between CIN 1 and CIN 2. This decision reaffirmed the two-tiered approach of LSIL and HSIL in previous TBS terminology.³ It has been shown that

there is less reproducibility for LSIL than for HSIL,²³ and that the rate of LSIL is more variable than the rate of HSIL.24 The accuracy rate of interpretation of LSIL is approximately 80 percent.²⁵ Of the 20 percent that are misclassified, almost one third are actually a higher grade lesion.

High-Grade Squamous Intraepithelial Lesion. The category of HSIL is unchanged in TBS 2001³ and includes moderate dysplasia, severe dysplasia, and carcinoma in situ, or CIN 2, 3 (Figure 4).

EPITHELIAL CELL ABNORMALITY, GLANDULAR

TBS 1988¹⁴ used the term "atypical glandular cells of undetermined significance" (AGUS) to describe "cells showing either endometrial or endocervical differentiation displaying nuclear atypia that exceeds obvious reactive or reparative changes but lack unequivocal features of invasive adenocarcinoma."14 It was suggested that qualifiers such as "favor reactive" and "favor neoplastic" could

The Authors

BARBARA S. APGAR, M.D., M.S., is clinical professor in the Department of Family Medicine at the University of Michigan Medical School, Ann Arbor. She received her medical degree from Texas Tech University Health Sciences Center School of Medicine, Lubbock, where she also completed a family practice residency. Dr. Apgar completed a faculty development fellowship at Michigan State University College of Human Medicine, East Lansing, and earned a master's degree in anatomy at the University of Michigan Medical School. Dr. Apgar is an associate editor of American Family Physician.

LAUREN ZOSCHNICK, M.D., is clinical assistant professor in the Department of Obstetrics and Gynecology at the University of Michigan Medical School. He is also the medical director of the University of Michigan Livonia Health Center, Livonia. He received his medical degree from Wayne State University School of Medicine, Detroit, and completed a residency in obstetrics and gynecology at the William Beaumont Medical Center, Royal Oak, Mich.

THOMAS C. WRIGHT, JR., M.D., is associate professor of pathology at the Columbia University College of Physicians and Surgeons, New York, N.Y. Dr. Wright is the director of the Division of Gynecological and Obstetrical Pathology at Columbia University and director of the Colposcopy Clinics at New York Presbyterian Hospital-Columbia Division, and co-author of the 2001 Bethesda Terminology. He received his medical degree from Harvard Medical School, Boston, and completed a residency in pathology at Brigham and Women's Hospital, also in Boston.

Address correspondence to Barbara S. Apgar, M.D., M.S., 883 Sciomeadow Dr., Ann Arbor, MI 48103 (e-mail: bapgar@umich.edu). Reprints are not available from the authors.

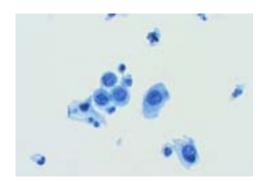

FIGURE 4. Cytologic features of enlarged nuclei and reduced cytoplasm resulting in a marked increase in the nuclear/cytoplasmic ratio, characteristic of a high-grade intraepithelial lesion (HSIL). The HSIL cell size is smaller than the cell size of a low-grade intraepithelial lesion (LSIL).

be used. The spectrum of AGUS ranged from benign-appearing reparative findings to adenocarcinoma in situ.

Several problems have arisen from the use of the term AGUS. Clinicians have been confused about the differentiation of AGUS and ASCUS, creating the risk that the benignsounding, but more problematic, AGUS may be undermanaged. A study²⁶ indicates that the term AGUS is a misnomer—rather than being a vague cytologic category, it actually represents a marker for significant glandular or squamous pathology. As many as 44 percent of women diagnosed with AGUS actually may be found on follow-up to have a squamous lesion.²⁷ In the previous study,²⁶ women in the category AGUS with a coexisting squamous abnormality were 9.7 times more likely to have histologic CIN 3 than women in the category AGUS, favor reactive.

In another study,²⁸ the overall positive predictive value for cervical cytology specimens with a glandular abnormality was approximately 73 percent for either significant glandular or squamous pathology and 56 percent for significant glandular pathology alone. The sensitivity of the cervical cytology for the diagnosis of adenocarcinoma and preinvasive glandular lesions was 45 to 76 percent.²⁹ One

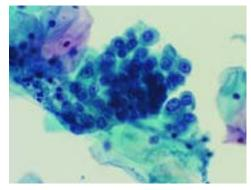

FIGURE 5. Liquid-based cytology specimen showing atypical glandular cells (AGC) of undetermined significance. The cells display nuclear atypia but lack unequivocal cytologic features of adenocarcinoma.

study³⁰ found that the false-negative rate in women with known cervical adenocarcinoma was 42 percent.

TBS 2001³ recommends that the term AGUS be replaced with the term "atypical glandular cell" (AGC) and that the "favor reactive" qualifier be eliminated.³ The laboratory will attempt to indicate whether the origin of the AGC is endocervical, endometrial, or unqualified (Figure 5). In addition, adenocarcinoma in situ (a new term in TBS 2001³) and "AGC, favor neoplastic," are listed as separate categories.

OTHER

TBS 20013 designates an "other" category for reporting normal or abnormal endometrial cells in women who are 40 years or older.³ The presence of even benign-appearing endometrial cells on cervical cytology in women who are at least 45 years of age is more often associated with endometrial adenocarcinoma and endometrial hyperplasia than with benign endometrium.31 However, according to TBS 2001,3 "cervical cytology is primarily a screening test for squamous epithelial lesions and squamous cancer. It is unreliable for the detection of endometrial lesions and should not be used to evaluate suspected endometrial abnormalities."3

The presence of even benign-appearing endometrial cells on cervical cytology in women who are at least 45 years of age is more often associated with endometrial adenocarcinoma and endometrial hyperplasia than with benign endometrium.

EDUCATIONAL NOTES AND ANCILLARY TESTING

In TBS 1988,1 the Papanicolaou test was viewed as a "consultation" between the cytopathologist and the clinician, thus encouraging the inclusion of comments on management. However, these educational comments were often misleading, because evidence-based management guidelines were unavailable and the cytopathologist usually did not know the patient's clinical history. Therefore, clinicians were unclear if they were obliged to follow the recommendations in the notes. TBS 20013 recommends that the use of optional written comments regarding the interpretation of a cytologic specimen be conveyed to the clinician as a means of clarification and information.3 However, when discussing issues, the 2001 Consensus Guidelines for the Management of Women with Cervical Cytological Abnormalities4 should be used when possible.

In TBS 2001,³ results of HPV DNA testing can be added if appropriate and, preferably, reported with the cytology results.3 If automated computer systems are used to scan slides, the type of system used and the result should be reported.3

The authors indicate that they do not have any conflicts of interests. Sources of funding: none reported.

REFERENCES

www.aafp.org/afp

- 1. The 1988 Bethesda System for reporting cervical/ vaginal cytological diagnoses. National Cancer Institute Workshop. JAMA 1989;262:931-4.
- 2. Broder S. From the National Institutes of Health. Rapid Communication—The Bethesda System for Reporting Cervical/Vaginal Cytologic Diagnoses— Report of the 1991 Bethesda Workshop. JAMA 1992;267:1892.

- Solomon D, Davey D, Kurman R, Moriarty A, O'Connor D, Prey M, et al. The 2001 Bethesda System: terminology for reporting results of cervical cytology. JAMA 2002;287:2114-9.
- Wright TC Jr, Cox JT, Massad LS, Twiggs LB, Wilkinson EJ; ASCCP-Sponsored Consensus Conference. 2001 Consensus Guidelines for the management of women with cervical cytological abnormalities. JAMA 2002;287:2120-9.
- Mintzer M, Curtis P, Resnick JC, Morrell D. The effect of the quality of Papanicolaou smears on the detection of cytologic abnormalities. Cancer 1999; 87:113-7.
- Bos AB, van Ballegooijen M, Elske van den Akkervan Marle M, Hanselaar AG, van Oortmarssen GJ, Habbema JD. Endocervical status is not predictive of the incidence of cervical cancer in the years after negative smears. Am J Clin Pathol 2001;115:851-5.
- O'Sullivan JP, A'Hern RP, Chapman PA, Jenkins L, Smith R, al-Nafussi A, et al. A case-control study of true-positive versus false-negative cervical smears in women with cervical intraepithelial neoplasia (CIN) III. Cytopathology 1998;9:155-61.
- Mitchell HS. Longitudinal analysis of histologic highgrade disease after negative cervical cytology according to endocervical status. Cancer 2001;93:237-40.
- Kost ER, Snyder RR, Schwartz LE, Hankins GD. The "less than optimal" cytology: importance in obstetric patients and in a routine gynecologic population. Obstet Gynecol 1993;81:127-30.
- Young W. Comparison of transformation zone sampling rates—a potentially useful indicator of smear taker performance. Cytopathology 2000;11:116-23.
- Jones BA, Davey DD. Quality management in gynecologic cytology using interlaboratory comparison. Arch Pathol Lab Med 2000;124:672-81.
- Ransdell JS, Davey DD, Zaleski S. Clinicopathologic correlation of the unsatisfactory Papanicolaou smear. Cancer 1997;81:139-43.
- 13. Davey DD. Bethesda 2001: science, technology, and democracy join forces for patient care. Diagn Cytopathol 2002;26:135-6.
- Kurman RJ, Solomon D. The Bethesda system for reporting cervical/vaginal cytologic diagnoses: definitions, criteria, and explanatory notes for terminology and specimen adequacy. New York, N.Y.: Springer-Verlag, 1994.
- Crum CP, Genest DR, Krane JF, Hogan C, Sun D, Bellerose B, et al. Subclassifying atypical squamous cells in Thin-Prep cervical cytology correlates with detection of high-risk human papillomavirus DNA. Am J Clin Pathol 1999;112:384-90.
- Jones BA, Novis DA. Cervical biopsy-cytology correlation. A College of American Pathologists Q-Probes study or 22,439 correlations in 348 laboratories. Arch Pathol Lab Med 1996;120:523-31.
- Lachman MF, Cavallo-Calvanese C. Qualification of atypical squamous cells of undetermined significance in an independent laboratory: is it useful or significant? Am J Obstet Gynecol 1998;179:421-9.

- Kinney WK, Manos M, Hurley LB, Ransley JE. Where's the high-grade cervical neoplasia? The importance of minimally abnormal Papanicolaou diagnoses. Obstet Gynecol 1998;91:973-6.
- Smith AE, Sherman ME, Scott DR, Tabbara SO, Dworkin L, Olson J, et al. Review of the Bethesda System atlas does not improve reproducibility or accuracy in the classification of atypical squamous cells of undetermined significance smears. Cancer 2000;90:201-6.
- Stoler MH, Schiffman M; Atypical Squamous Cells of Undetermined Significance–Low-grade Squamous Intraepithelial Lesion Triage Study (ALTS) Group. Interobserver reproducibility of cervical cytologic and histologic interpretations: realistic estimates for the ASCUS-LSIL Triage Study. JAMA 2001;285:1500-5.
- Sherman ME, Tabbara SO, Scott DR, Kurman RJ, Glass AG, Manos MM, et al. "ASCUS, rule out HSIL": cytologic features, histologic correlates, and human papillomavirus detection. Mod Pathol 1999;12:335-42.
- Sherman ME, Solomon D, Schiffman M; ASCUS LSIL Triage Study Group. Qualification of ASCUS. A comparison of equivocal LSIL and equivocal HSIL in cervical cytology in the ASCUS LSIL Triage Study. Am J Clin Pathol 2001;116:386-94.
- 23. Joste NE, Rushing L, Granados R, Zitz JC, Genest DR, Crum CP, et al. Bethesda classification of cervicovaginal smears: reproducibility and viral correlates. Hum Pathol 1996;27:581-5.
- Davey DD, Naryshkin S, Nielsen ML, Kline TS. Atypical squamous cells of undetermined significance: interlaboratory comparison and quality assurance monitors. Diagn Cytopathol 1994;11:390-6.
- Duggan MA, Brasher PM. Accuracy of Pap tests reported as CIN I. Diagn Cytopathol 1999;21:129-36
- 26. Geier CS, Wilson M, Creasman W. Clinical evaluation of atypical glandular cells of undetermined significance. Am J Obstet Gynecol 2001;184:64-9.
- Davey DD, Woodhouse S, Styer P, Stastny J, Mody D. Atypical epithelial cells and specimen adequacy: current laboratory practices of participants in the college of American pathologists interlaboratory comparison program in cervicovaginal cytology. Arch Pathol Lab Med 2000:124:203-11.
- Mathers ME, Johnson SJ, Wadehra V. How predictive is a cervical smear suggesting glandular neoplasia? Cytopathology 2002;13:83-91.
- 29. Krane JF, Granter SR, Trask CE, Hogan CL, Lee KR. Papanicolaou smear sensitivity for the detection of adenocarcinoma of the cervix: a study of 49 cases. Cancer 2001:93:8-15.
- Schoolland M, Allpress S, Sterrett GF. Adenocarcinoma of the cervix. Cancer 2002;96:5-13.
- 31. Karim BO, Burroughs FH, Rosenthal DL, Ali SZ. Endometrial-type cells in cervico-vaginal smears: clinical significance and cytopathologic correlates. Diagn Cytopathol 2002;26:123-7.